25 year old female presents with persistent flu-like symptoms



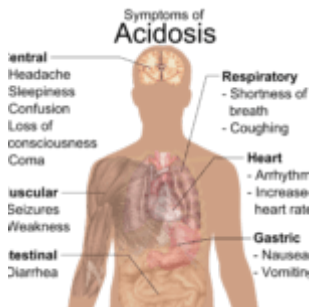

- [Patient presentation](#)
- [History](#)
- [Differential Diagnosis](#)
- [Examination](#)
- [Investigations](#)
- [Discussion](#)
- [Treatment](#)
- [Final outcome](#)
- [References](#)
- [Evaluation - Questions & answers](#)

Patient presentation

A 25 year old female presents to her primary healthcare clinic complaining of flu-like symptoms which consist of a fever, headache, myalgia, abdominal pain, nausea and fatigue.

Acknowledgement

This case study was kindly provided by Dr Monica Mercer from Immunopaedia

History

Ms L is a 25 year old female who lives in an informal settlement in Johannesburg. She shares a 2 roomed house with two adult cousins and her boyfriend. They have electricity and running water. She is employed part time as a domestic worker and is often the only breadwinner for the household.

8 months ago

She was admitted to hospital for cryptococcal meningitis for which she was successfully treated. At this time she was diagnosed as HIV infected with a CD4 count of 115 and a viral load (VL) of 25000 copies. She was started on an antiretroviral regimen which consists of [lamivudine](#) (3TC), [stavudine](#) (d4T) and [efavirenz](#) (EFV).

2 months ago

She was responding well to therapy and her [CD4 count](#) increased to 450 and her viral load was undetectable at <25 copies.

1 week ago

She came to the clinic complaining of weakness, myalgia, headache, nausea and general flu-like symptoms. She also complained of a non-tender lump on her left thigh. She was prescribed [acetaminophen](#) and told to return in one week if her symptoms did not improve.

Differential Diagnosis

- Influenza
- Cryptococcus meningitis
- IRIS- unlikely because she has been on treatment for 8 months
- Defaulting on treatment
- Drug toxicity

Examination

Vitals:

BP: 105/55

Temp: 37.5°C

Respiratory rate: 24

Pulse: 100

Abdominal Examination:

Right upper abdomen is very tender on palpation.

Hepatomegaly is noted

Lower Limb Examination:

Small, soft, mobile, non-tender tumor found on medial aspect of left thigh. This has been identified as a lipoma.

The remainder of the examination is nil of note

Investigations

| | |
|---------------------------|--------------|
| Leukocyte Esterase | Trace |
| Glucose | Negative |
| Protein | Negative |
| Ketones | Trace |
| Blood | Negative |

| | | |
|------------------|------------|-------------------------|
| Na | 138 | (135-147 mmol/l) |
| K | 4 | (3.3-5.0 mmol/l) |
| Cl | 100 | (99-103 umol/l) |
| HCO ₃ | 14 | (18-29 mmol/l) |
| Urea | 7.2 | (2.5-6.4 mmol/l) |
| Creatinine | 170 | (62-115 mmol/l) |
| Anion Gap | 28 | (10-18 mmol/l) |

| | | |
|------------------------|----------|----------------------|
| Total Bilirubin | 3 | (3-18 umol/l) |
| Direct Bilirubin | 1.7 | (0-5 umol/l) |
| ALP | 52 | (30-120 U/L) |
| GGT | 15 | (5-35 U/L) |
| ALT | 90 | (5-45 U/L) |
| AST | 85 | (5-45 U/L) |
| Lactate | 8 | (<1.5 mmol/l) |

| | |
|---------------------------|-----------------------------------------------------------|
| Ultrasound of her abdomen | Confirmed the hepatomegaly and showed fatty infiltration. |
|---------------------------|-----------------------------------------------------------|

Discussion

From our results we see this patient has a metabolic acidosis. The diagnosis of metabolic acidosis is based on a calculation which estimates the unmeasured anions and is called the anion gap. The formula used is $(Na + K) - (Cl - HCO_3)$.

In this case we have a raised anion gap which indicates the patient has a metabolic acidosis.

Causes of metabolic acidosis

This occurs due to an increase in production of organic acids, resulting in a fall in HCO_3 or other unmeasured anions and is thus associated with the accumulation of acids.

Causes include:

- Lactic acidosis caused by sepsis, shock or hypoxia
- Urate caused by renal failure
- Ketones caused by diabetes mellitus, alcohol or starvation
- Drugs (salicylates, biguanides, ethylene, NRTIs)

Treatment

- Patient was admitted to hospital
- All HIV medication was stopped
- [L-carnitine](#) 50mg/kg was given per day
- Blood lactate levels measured daily

Final outcome

After 20 days her blood results were within normal ranges.

Her CD4 count has however dropped down to 250 and her viral load has increased to 10000 copies. Her declining [CD4 count](#) requires that she be carefully monitored and as soon as she reaches 200 she must go back onto [ARV](#) therapy. Which will again consist of two NRTIs and an NNRTI, but she will be given two different NRTIs. Fortunately toxicity does not extend to all the drugs in this class.

| | Values | Normal Limits |
|----------------------------------|--------|------------------|
| Urea Creatinine and Electrolytes | | |
| Na | 136 | 135 – 147 mmol/l |
| K: | 4 | 3.3 – 5.0 mmol/l |
| Cl: | 103 | 99 – 103 µmol/l |
| HCO ₃ : | 21 | 19 – 29 mmol/l |
| Urea: | 6 | 2.5 – 6.4 mmol/l |
| Creatinine: | 110 | 62 – 115 mmol/l |
| Anion Gap | 16 | 10 – 18 mmol/l |
| Lactate | 1 | <1.5 mmol/l |

References

Yann-Erick Claessens et al. (2003) Bench-to-bedside review: Severe lactic acidosis in HIV patients treated with nucleoside analogue reverse transcriptase inhibitors. Crit Care. 2003; 7(3): 226–232. Fz

[Link to Article](#)

Fauci and Lane. (2005) Chapter in Harrison's Principles of Internal Medicine, Volume 1. 16th edition. Section 14: 1125-1137.

Additional discussion points have been adapted from a similar case located in [The Body](#)

Evaluation – Questions & answers

What is the diagnosis?

A drug induced lactic acidosis specifically a NRTI induced lactic acidosis with evidence of hepatic steatosis and lipodystrophy.

How does lactic acidosis occur?

Mitochondria are the energy organelles of all cells. Through the process of cellular respiration the mitochondria produce and store adenosine triphosphate (ATP). This is broken down when energy is needed by cells. The distribution of mitochondria varies depending on the energy requirements of the tissue they reside in. Furthermore mitochondria have their own DNA called mtDNA which is replicated by the enzyme polymerase gamma. Studies have shown that this is a very similar enzyme to reverse transcriptase in HIV. Therefore antiretroviral drugs which inhibit reverse transcriptase may also inhibit polymerase gamma, affecting the replication of mitochondria and the organelles' repair processes. This results in increasing numbers of non functioning mitochondria with a decreased ability to produce energy aerobically. Anaerobic energy production becomes activated which produces lactate as a bi- product. This is released into the blood

stream and cleared by the liver. Typically anaerobic respiration is a reserve system and only used when tissue demands are high. However in this case anaerobic respiration becomes excessive, more lactate is produced and accumulates causing lactic acidosis. Thus NRTIs can cause dysfunctions which result in toxicity.

What are the signs and symptoms of mitochondrial toxicity which occur with NRTIs?

Metabolic – lipodystrophy

Hepatic or gastrointestinal- steatosis, lactic acidosis, pancreatitis

Neuromuscular – myopathy or polyneuropathy

Haematologic – pancytopenias

Nephrologic – proximal renal tubular dysfunction

What are the clinical features of NRTI toxicity?

- Nausea and vomiting
- Abdominal pain
- Hepatomegaly
- Tachypnoea
- Asthenia
- Metabolic acidosis
- Lactic acidosis

How does hepatic steatosis occur?

Due to mitochondrial dysfunction hepatic mitochondria cannot adequately oxidize fatty acid, with the result that triglycerides accumulate as lipid vesicles in the hepatocytes. This causes acute microvascular steatosis which can result in liver failure and even death.

What are the risks of prolonged lactic acidosis?

Progression of lactic acidosis can lead to irreversible multi-organ failure and death despite drug withdrawal.

What is the importance of performing blood lactate levels?

Initial lactate levels can predict the course in symptomatic lactic acidosis related to the use of NRTIs. Initial blood lactate levels below 9mmol/L are associated with a less severe

disorder and treatment is usually successful. When levels are above 9mmol/L it is often predictive of a fatal outcome.